WMA-3 2019

Proceedings of the Third Workshop on Multidisciplinary and Its Applications

Medan, Indonesia 11-14 December 2019

EDITORS

Robbi Rahim Ansari Saleh Ahmar Janner Simarmata Dahlan Abdullah



WMA-3

Proceedings of the Third Workshop on Multidisciplinary and Its Applications, WMA-3 2019, 11-14 December 2019, Medan, Indonesia

As an annual event, Workshop on Multidisciplinarity and Its Applications (WMA) 2019 continued the agenda to bring together researcher, academics, experts and professionals for attending workshop by applying multidisciplinary approaches. In 2019, this event successfully held this event for the third time in 11-14 December at STMIK Budi Darma, Medan, Indonesia. There were 80 papers presented during 2 days workshop related with Information Technology, Computer Science, E-Learning, M-Learning, Science Education, E-Economy. Each contributed paper was refereed before being accepted for publication. The double-blind peer reviewed was used in the paper selection. From all papers submitted, there were at least 30 papers were accepted successfully for publication based on their area of interest, relevance, research by applying multidisciplinary.

Editor(s): Robbi Rahim (Sekolah Tinggi Ilmu Manajemen Sukma,Indonesia), Ansari Saleh Ahmar (Universitas Negeri Makassar, Indonesia), Janner Simarmata (Universitas Negeri Medan, Indonesia) and Dahlan Abdullah (Universitas Malikussaleh, Indonesia)

Publisher EAI ISBN 978-1-63190-232-1 ISSN 2593-7650 Series CCER Conference dates 11th-14th Dec 2019 Location Medan, Indonesia Appeared in EUDL 2020-03-11 Copyright © 2020-2023 EAI

1 2 3 4 5 6 Next Last

An Evaluation of EFL Teachers' Perceptions of Blended Learning

Research Article in Proceedings of the Third Workshop on Multidisciplinary and Its Applications, WMA-3 2019, 11-14 December 2019, Medan, Indonesia

Deana Ismayana, Herri Mulyono, Gunawan Suryoputro, Cahya Komara

Application of the Concept of Eco Office Building at Library of Users Universitas Sumatera Utara

Research Article in Proceedings of the Third Workshop on Multidisciplinary and Its Applications, WMA-3 2019, 11-14 December 2019, Medan, Indonesia

Himma Dewiyana, Bandot Sumardiyono

Control of Pests in Saline Paddy of Percut, Northern Sumatera

Research Article in Proceedings of the Third Workshop on Multidisciplinary and Its Applications, WMA-3 2019, 11-14 December 2019, Medan, Indonesia

Ameilia Zuliyanti Siregar, Y Yurnaliza

Implementing Total Quality Management in Christian Lesson Research Article in Proceedings of the Third Workshop on Multidisciplinary and Its Applications, WMA-3 2019, 11-14 December 2019, Medan, Indonesia Desi Tahlia Putry, I Putu Ayub Darmawan, Edi Sujoko

Models of Literacy Media in Improving Reading Skill of Early Grade Students Research Article in Proceedings of the Third Workshop on Multidisciplinary and Its Applications, WMA-3 2019, 11-14 December 2019, Medan, Indonesia M. Habibi, Elfia Sukma, Chandra Chandra, Ari Suriani, Nur Fadillah

Types And Levels Of Writing Anxiety Among Indonesian Secondary School And University Students Research Article in Proceedings of the Third Workshop on Multidisciplinary and Its Applications, WMA-3 2019, 11-14 December 2019, Medan, Indonesia

Anggi Rizky Liestyana, Herri Mulyono, Silih Warni, Gunawan Suryoputro

Utilization of Clamshell as Filler and Addition of Sikafume on The Examination of High Quality Concrete Research Article in Proceedings of the Third Workshop on Multidisciplinary and Its Applications, WMA-3 2019, 11-14 December 2019, Medan, Indonesia Ellyza Chairina, Sri Asfiati, Subur Panjaitan The Strategy to Maintain an Incremental Game for Android Originated from Indonesia's Om Telolet Om Phenomenon Idea Using The SWOT-MAGIQ Approach

Research Article in Proceedings of the Third Workshop on Multidisciplinary and Its Applications, WMA-3 2019, 11-14 December 2019, Medan, Indonesia

Erlin Windia Ambarsari, Achmad Daengs GS, Dewi Mustari, Lies Sunarmintyastuti, Robbi Rahim

The Strict Liability of Polluting Corporations Caused Land Fires That Pose a Serious Threat to the Environment Research Article in Proceedings of the Third Workshop on Multidisciplinary and Its Applications, WMA-3 2019, 11-14 December 2019, Medan, Indonesia

Rony Andre Christian Naldo, Bismar Nasution, Alvi Syahrin, Ningrum Natasya Sirait

Acute pseudeomembran candidiasis in a patient with high erythrocyte dedimentation rate and leucocyte Research Article in Proceedings of the Third Workshop on Multidisciplinary and Its Applications, WMA-3 2019, 11-14 December 2019, Medan, Indonesia

A Bakar, V Ningrum, Khairiati Khairiati, A Parlindungan, T Wulandari, Shih-Chieh Lee

Analyzing of extracurricular program management technical in junior high school Research Article in Proceedings of the Third Workshop on Multidisciplinary and Its Applications, WMA-3 2019, 11-14 December 2019, Medan, Indonesia

H Alkadri, Nellitawati Nellitawati, Syahril Syahril, E Ramli, Jasrial Jasrial, L Susanti, T A Ningrum

Design of learning modules writing factual text based on discovery learning by using mobile devices Research Article in Proceedings of the Third Workshop on Multidisciplinary and Its Applications, WMA-3 2019, 11-14 December 2019, Medan, Indonesia

S Ramadhan, Y Asri, E Sukma, V Indriyani

Levels of reading comprehension questions in EFL classroom: higher order thinking skills (HOTS) Research Article in Proceedings of the Third Workshop on Multidisciplinary and Its Applications, WMA-3 2019, 11-14 December 2019, Medan, Indonesia Y Zainil, M S Lena

Mind mapping effect on the students' achievement in civic education for elementary school students Research Article in Proceedings of the Third Workshop on Multidisciplinary and Its Applications, WMA-3 2019, 11-14 December 2019, Medan, Indonesia Reinita Reinita, F Suarman, H Sakdiah

Social studies learning activities in group investigation learning models using animation media for elementary school Research Article in Proceedings of the Third Workshop on Multidisciplinary and Its Applications. WMA-3 2019, 11-14 December

Acute pseudeomembran candidiasis in a patient with high erythrocyte dedimentation rate and leucocyte

A Bakar¹, V Ningrum², Khairiati³, A Parlindungan⁴, T Wulandari⁵, Shih-Chieh Lee⁵ {abuba.mmed@gmail.com}

¹Department of Oral Medicine, Faculty of Dentistry, Baiturrahmah University, Padang, Indonesia ²Department of Pediatric Dentistry, Faculty of Dentistry, Baiturrahmah University, Padang, Indonesia ³Program of Dental Profession, Faculty of Dentistry, Baiturrahmah University, Padang, Indonesia ^{4,5}Department of Food Science and Biotechnology, Dayeh University, Dacun, Changhua, Taiwan

Abstract. Candidiasis is a primary or secondary infections caused by fungi of the genus Candida, especially Candida albicans. Candidiasis is callled opportunistic infectious agents. This relates to local or systemic factors, which are caused due to antibiotics, corticosteroid, xerostomia, systemic disorders such as diabetes or immune defects, immunosuppressive treatment, AIDS, leukemia and lymphoma as well as chemotherapy. A 53-year-old male patient came to Baiturrahmah Dental Academic Hospital with complaints of pain on the tongue since 2 weeks ago and felt his mouth feel dry and uncomfortable and suspected to be diagnosed acute pseudomembran candidiasis. Management of the case was topical anti-fungal drugs such as nystatin oral suspension, vitamin C, and a topical antiseptic mouthwash containing heksetidin. Education about hygiene and oral health, as well as a healthy diet was given to the patient. Investigations such as blood tests recommended in patients to investigate the possibility of systemic disease (high leucocyte and erythrocyte sedimentation rat/ESR) L associated with oral lesions in patients.

Keywords : Candidiasis, Management, ESR

1. Introduction

Various infectious diseases that affect the body that are associated with changes in oral mucosa. These infections can be bacterial, viral and parasitic infections. Candidiasis is one of the lesions in the oral cavity that often occurs associated with immunodeficiency. This lesion is a primary or secondary infectious disease caused by fungi of the genus Candida, especially Candida albicans. Candidiasis may occurs due to an impaired immune response. Also called an opportunistic infectious agent, which can cause disease if the body's defense mechanism is disrupted [1] [2] [3].

Candidiasis can be white and red lesions, candidiasis is divided into 5 types based on clinical features and other infectious history, including acute pseudomembrane (thrush), acute atrophic candidiasis (antibiotic evening mouth), chronic atrophic candidiasis (chronic denture stomatitis), chronic keratotic candidiasis (hyperplastic), and angular cheilitis [1]. Clinical features of acute pseudomembranous candidiasis (thrush) appear as clustered, diffuse, clotted white mucosal plaques that can be removed and leave the surface red, rough, or bleeding. This is a normal microflora disorder in the mouth that becomes a pathogen associated with local and systemic factors, including caused by antibiotics, costicosteroids, xerostomia, sufferers

who become weak due to systemic diseases or immune defects such as diabetes, immunosuppression, AIDS, anemia, leukemia and lymphoma and chemotherapy. Usually found on the buccal mucosa, tongue, and soft palate. These lesions are usually accompanied by minimal symptoms, but in severe cases can cause burning, dysphagia (difficulty swallowing), uncomfortable feeling in the mouth such as metallic taste, bitter, salty [1] [4] [5][6][7][8] [9].

Acute atrophic candidiasis (antibiotic sore mouth) is an infection that occurs due to the use of broad spectrum antibiotics. This infection has an imbalance in the oral ecosystem between Lactobacillus acidophilus and Candida albicans, where there is a decline in the population of lactobacillus and allows candida to thrive due to the use of antibiotics. Acute atrophic candidiasis causes the mucosal surface to peel and appear as diffuse red spots that do not arise, if the tongue is generally found on the surface without the filiform papillae, pain such as burning and itching is the main complaint. Chronic atrophic candidiasis (denture stomatitis) in the form of red lesions is mostly found in patients with complete denture and some who use denture during sleep [1] [5] [6] [8][10].

Chronic keratotic candidiasis (hyperplastic) is generally found in the labial commissure in the form of white patches that cannot be removed so that the diagnosis must be determined by biopsy5. In addition, angular cheilitis caused by Candida albicans clinically appears red and cracked or in the form of fissures at the corners of the lips, often found in elderly and toothless patients. Angular cheilitis can also be caused by various factors, such as Candida albicans, nutritional deficiencies such as Fe, Vitamin B, Folic Acid, or a combination with candidiasis and bacterial infections [3]. This case report will describe patients with a clinical picture of acute pseudomembranous candidiasis accompanied by xerostomia, angular cheilitis, and suspected systemic infections (high leucocyte and ESR).

2. Case Report

A 53-year-old male patient came to Baiturrahmah Dental Academic Hospital with complaints of pain on the tongue since 2 weeks ago, and felt his mouth feel dry and uncomfortable. Patient s said there were white spots that are increasingly clear on the surface of the tongue, and increasingly sore every day. The tongue's surface gets more sore when the patient eats spicy food, and decreases when the patient drinks warm water. The patient was afebris and the pain of his tongue has never been treated. Extra oral examination is known to be not palpable submandibular glands. Intra-oral examination shwed white plaques, such as velvet which can be wiped and leave a rough surface on the dorsum of the tongue and buccal mucosa. In addition, the surface of the tongue is red with atrophy of the filiform and papillary papilla, angular cheilitis in the form of red fissures on the right and left corners of the lips (Figure 1). There were periodontal abscess in tooth 14, radic in all regions of the teeth in the maxilla except missing regions 12, 21, 36, 46. The patient's oral hygiene is poor. The patient suspected to be diagnosed acute pseudomembranous candidiasis.

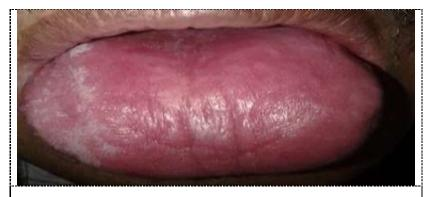

Figure 1. Papila filiformis and fungiformis atrophy on the dorsum of tongue

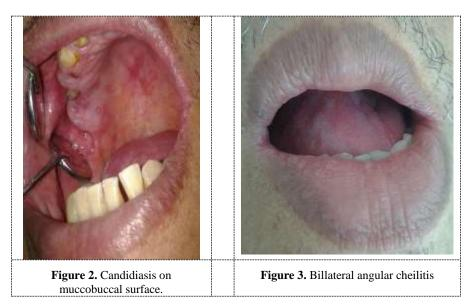

3. Case management

Management was the administration of a topical anti-fungal drug of an oral nystatin 4 times a day by means of the drug being dropped into the mouth and left temporarily before being swallowed. In addition, 500 mg of vitamin C as many as 10 tablets taken 1 time a day after meals. Topical antiseptics mouthwash containing hexetidine were also given, consumed in the morning and evening as much as 15 ml for 30 seconds.

Education about dental and oral health was provided. Investigation in the form of referral laboratory tests with blood tests was also investigated to find out the possibility of systemic diseases associated with oral lesions in patient.

The first control in the patient was done after the first visit. The pain on the surface of the tongue was reduced. The oral condition changes were not sigificant. White plaques were still found on the mucosa, the dorsum of the tongue and the lower part of the tongue were partial

atrophy of the filiform and fungiform papillae, and slight red fissures at the corners of the lips (Fig. 2). On a complete blood test in UPTD Balai Laboratorium Kesehatan, West Sumatera (No. K.5910/LHU/BLK-SB/XI/2014), it is known that there was an increase in the number of leukocytes and the ESR that exceeds normal. Topical anti-fungal drugs in the form of oral nystatin suspension were re-prescribed to the patient.

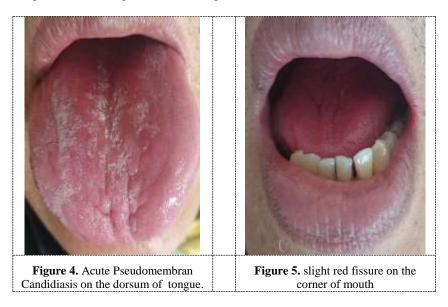

 Table 1. Results of complete blood tests and peripheral blood images showing increased numbers of leukocytes and ESR, and neutrophilic leukocytosis shift to the left

No	Parameter	Unit	Reference Score	Results	Method	
					Specification	
1	Haemoglobin	g/dl	13.0-18.0	13.1	Autohemotology	
					Analyzer	
2	Leukocyte	/mm ³	4,000-11,000	16,500	Impedance	
3	Erythrocyte sedimentation rate	mm/hour	<10	106	Westergren	
4	Basophil	%	0-1	0	Microscopic	
	Eosinophil	%	1-3	1	Microscopic	
	Stem neutrophil	%	2-6	8	Microscopic	
	Segment neutrophil	%	50-70	72	Microscopic	
	Lymphocyte	%	20-40	16	Microscopic	
	Monocyte	%	2-8	3	Microscopic	
5	Erythrocyte	/mm ³	4.5-5.5 millions	3.97 millions	Impedence	
6	Thrombocyte	/mm ³	150-400 thousands	345 thousands	Impedence	
7	Hematocrit	Vol%	40-50	38	Autohemotology	
					Analyzer	
8	MCV	μ^3	82-92	95	Autohemotology	
					Analyzer	
9	MCH	Pikogram	27-31	33	Autohemotology	
					Analyzer	
10	MCHC	%	32-36	35	Autohemotology	
					Analyzer	

No	Parameter		Unit	Reference Score	Results	Method Specification
11	Peripheral cells	blood	-	-	-	-
	Erythrocyte		-	-	Nomochrome anisitosis	Microscopic
	Leucocyte		-	-	Leucocytosis neutrophilia shift to the left with neutrophil degeneration sign.	Microscopic
	Thrombocyte		-	-	Sufficient number	Microscopic

4. Discussion

In addition to subjective and objective examination, patients were also advised to carry out blood tests to find out if there was manifestation of systemic diseases. From the results of a complete blood test, it was found that there was an increase in the number of leukocytes and ESR that exceeded normal in patients, namely the number of leukocytes was 16,500 / mm3 and the ESR was 106 mm / hour. This proves that there is an inflammatory process in the patient's body. Increased leukocytes / leukocytosis was a normal response to infection or inflammatory processes. Increased ESRs accompany most inflammatory diseases, both local and systemic. Most acute and chronic inflammatory diseases and neoplasms are associated with increased ESR [9] [11] [12]. On complete blood tests, increased neutrophil counts indicate bacterial sepsis [13].

The results of examination of peripheral blood images in patients showed neutrophilic leukocytes shift to the left with signs of neutrophil degeneration. Shift to the left was the term used to explain the increase in the proportion of immature leukocytes (usually neutrophils) found in the blood of people who was infected[11] [12]. This showed an infection in the patient's body. Acute pseudomembranous candidiasis in the case is a normal microflora disruption in the mouth that is thought to be associated with xerostomia, leukocyte damage, and patients who become weak due to systemic disease [4].

Correcting local causes such as hyposalivation, improving oral hygiene, and using antifungal agents were the standard management4. Management in the above case is the administration of a topical anti-fungal drug in the form of an oral suspension containing 100,000 IU nystatin. The shape of the suspension was easier to use in patients suffering from xerostomia which may be difficult to dissolve the tablet [4] [8] [10] [14]. Nystatin was an antifungal antibiotic derived from Streptomyces noursei, which works fungistatic, damaged the fungal cell wall. Nystatin binded to ergosterol, where ergosterol was needed for the formation of fungal cell walls. This may resulted in damage to the cell membrane and increased permeability, so that the intracellular components that were important for cell life seep out and eventually the fungal cells will die [2] [10] [15].

In addition, oral administration of vitamin C was useful to help healing process, and play a role in the formation of collagen. Collagen was a protein compound that affects the structural integrity of all connective tissues so that it played a role in wound healing. In addition, it increases the absorption and metabolism of Fe, Vitamin C was generally found in vegetables and fruits[16] [17].

Topical antiseptics of mouthwash containing 0.1% hexetidine were also given to improve oral hygiene. Hexetidine was a broad-spectrum antibacterial with low concentration useful for microorganisms in the oral cavity. Hexetidine had antibacterial properties, useful for Gram positive and Gram negative bacteria, and reduced inflammation. In addition, this mouthwash was used for oral thrush and maintaining oral hygiene [18]. Healing of candidiasis was not seen at the time of contro. The white plaque grows larger and spreads on the dorsum of the tongue (Figure 3). Recurrent candidiasis can be a symptom or sign of a poor health problem4. In this case, the patient-given medical referrals for internal medicine specialists. In addition to giving topical anti-fungal and topical antiseptic drugs, patient was instructed to maintain the cleanliness of the oral cavity and undergo a healthy diet.

5. Conclusions

Acute pseudomembranous candidiasis is one type of candidiasis which is a primary or secondary infectious disease caused by fungi of the genus Candida, especially Candida albicans. Candidiasis is often referred to as an opportunistic infectious agent. Candidiasis in patients is thought to be associated with xerostomia, leukocyte damage, and patients who become weak due to systemic diseases, because from the results of blood tests showed an increase in the number of leukocytes and ESR. Management was the administration of topical anti-fungal drugs in the form of oral nystatin suspension, vitamin C 500 mg, and topical antiseptics in the form of mouthwash containing hexetidine. In addition, education regarding hygiene and dental and oral health, and a healthy diet are also given to patients.

Acknowledgments

Thank you for all the elements involved in this research.

References

- Ibsen O A C and Phelan J A 1992 Oral Pathology for the Dental Hygienist (Philadelphia P A:: W.B. Saunders Company)
- [2] Scully C 2014 Scully's Medical Problems in Dentistry E-Book (China:Elsevier Health Sciences)
- [3] Singh A, Verma R, Murari A and Agrawal 2014 J Oral Maxillofac Pathol 18 S81-S5
 [4] Scully C 2008 Oral and Maxillofacial Medicine: The Basis of Diagnosis and Treatment (UK: Elsevier)
- [5] Langlais R P and Miller C S 2003 Color Atlas of Common Oral Diseases (Philadelphia:Lippincott Williams & Wilkins)
- [6] Neville B W 2002 Oral & Maxillofacial Pathology (Philadelphia:W.B. Saunders)

- [7] Pindborg J J 1973 Atlas of Diseases of the Oral Mucosa (Philadelphia:Saunders)
- [8] Coulthard P 2008 Master Dentistry Text and Evolve EBooks Package: Volume 1: Oral and Maxillofacial Surgery, Radiology, Pathology and Oral Medicine (Edinburgh:Elsevier Health Sciences)
- [9] Bensadoun R J, Patton L L, Lalla R V and Epstein J B 2011 Support Care Cancer 19 737
- [10] Lyu X, Zhao C, Yan Z-M and Hua H 2016 Drug design, development and therapy 10 1161
- [11] Corwin E J 2008 Handbook of Pathophysiology (Philadelphia:Wolters Kluwer Health/Lippincott Williams & Wilkins)
- [12] Sacher R A, McPherson R A, Campos J M and Widmann F K *Widmann's Clinical Interpretation* of Laboratory Tests (Philadelphia:Davis)
- [13] Davey P 2010 Medicine at a Glance (Chicester: Wiley)
 [14] Garcia-Cuesta C, Sarrion-Pérez M-G and Bagán J V 2014 Journal of Clinical and Experimental dentistr 6 e576
- [15] Woo T M and Wynne A L 2011 *Pharmacotherapeutics for Nurse Practitioner Prescribers* (Philadelphia:F.A. Davis Company)
- [16] Almatsier S 2010 Prinsip dasar ilmu gizi (Jakarta:Gramedia Pustaka Utama)
- [17] Sroda R 2009 Nutrition for a Healthy Mouth (Philadelphia:Lippincott Williams & Wilkins)
- [18] Jeske A H 2013 Mosby's Dental Drug Reference (Texas:Elsevier Health Sciences Division)

No: 084WB04042020

WEBINAR ON MEDICAL AND HEALTH PROFESSIONS EDUCATION CLUSTER OF MEDICAL EDUCATION CENTER - IMERI-FMUI



ficate



PRESENTED TO

drg. Abu Bakar, MMedEd

As a Participant in

WEBINAR 4

Leadership and Change Management in Health Professions Education during COVID-19 Pandemic

April 23, 2020

Conducted by Cluster of Medical Education Center (MedEC) IMERI-FMUI in collaboration with Department of Medical Education Faculty of Medicine Universitas Indonesia I Medical Education Unit Faculty of Medicine Universitas Indonesia I Department of Medical Education & Bioethics Faculty of Medicine, Public Health, and Nursing Universitas Gadjah Mada I Indonesia Association of Medical and Health Professions Education (I AM HPE) I Perhimpunan Pengkaji Ilmu Pendidikan Kedokteran Indonesia (PERPIPKI)

Prof. dr. Badriul Hegar, PhD, Sp.A (K) Director of Indonesian Medical Education and Research Institute (IMERI)



dr. Ardi Findyartini, PhD Head of Cluster of Medical Education Center IMERI

dr. Mora Claramita, MHPE, PhD Chairman of I AM-HPE



Prof. Dr. dr. Marcellus Simadibrata, SpPD-KGEH, FACG, FINASIM, FASGE Chairman of PERPIPKI